Gastric GIST.

Axial and coronal CT images of a gastro-intestinal stromal tumour (arrowed) in the fundus of the stomach.

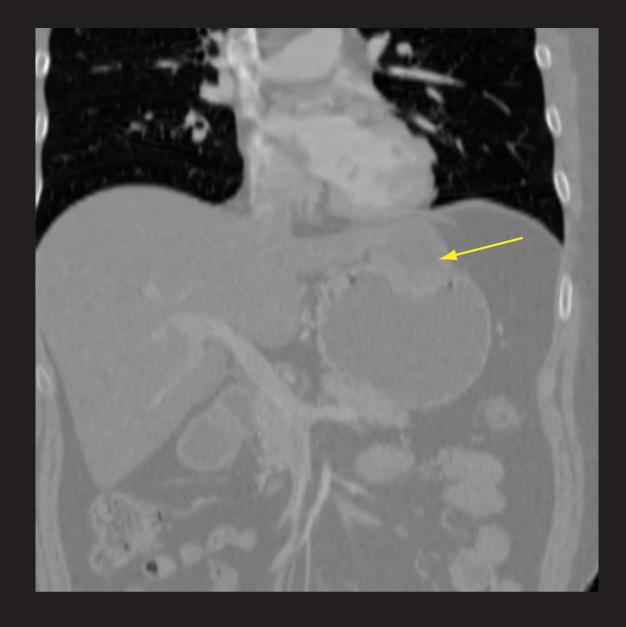

Coronal view

Axial view

